MY ANATOMY

INTERNAL REPRODUCTIVE SYSTEM



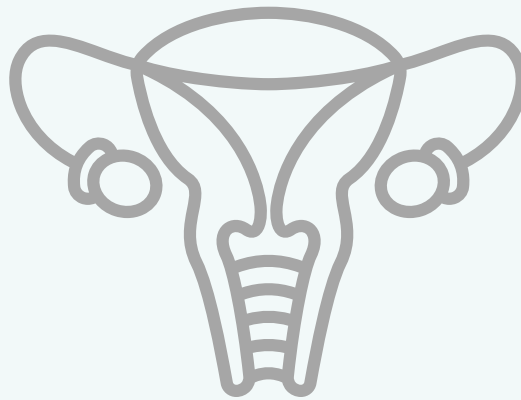

Consists of: labia majora, labia minora, clitoris, hymen, urethra, vaginal opening

EXTERNAL REPRODUCTIVE SYSTEM



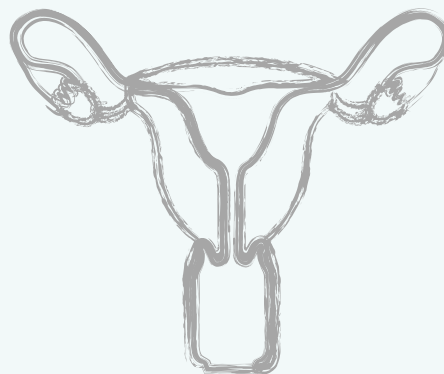

Consists of: ovaries, fallopian tubes, uterus, cervix, vagina

MALE ANATOMY

MALE REPRODUCTIVE SYSTEM



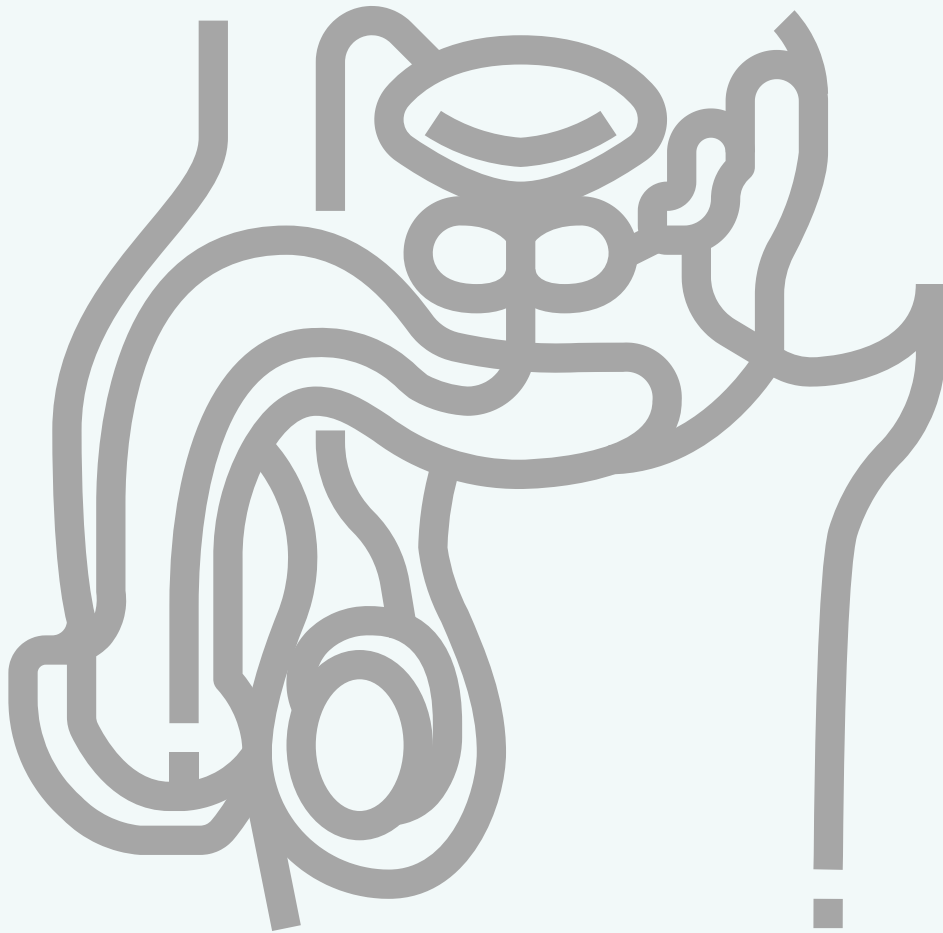

Consists of: penis, urethra, scrotum, testes, epididymis, van deferens, seminal vesicles, prostate gland